



Carotid Duplex Report

Patient Name: SCHNEIDER, ROBERT
DOB: 1-Mar-55

Physician: RASTOGI
Exam Date: 3-Aug-23

Right	ICA	CCA
*PSV:	70	73
*EDV:	20	24
RICA STENOSIS:	< 20%	

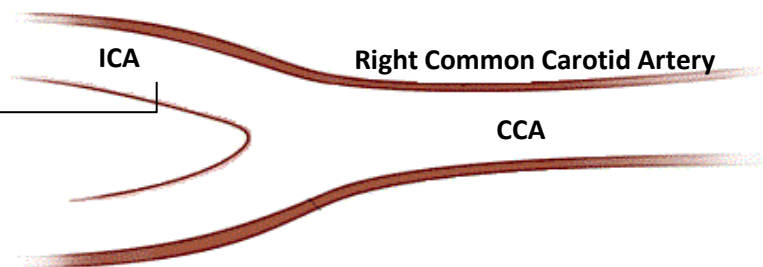

Left	ICA	CCA
*PSV:	63	65
*EDV:	23	19
LICA STENOSIS:	< 20%	

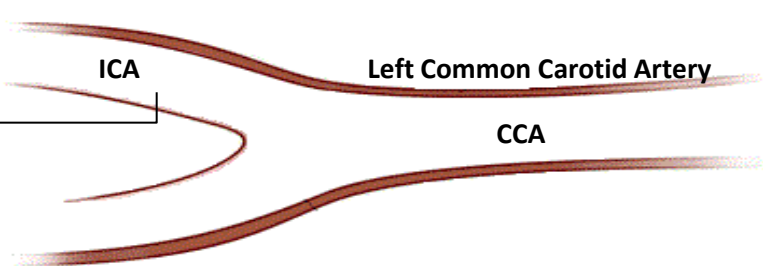

Left Vertebral Artery
Velocity: 49
Direction: Antegrade

Right Vertebral Artery
Velocity: 34
Direction: Antegrade

Vertebral Artery



COMMENT: Dynamic ultrasound scanning of the neck was performed with carotid duplex (Doppler & B-Mode ultrasound) arterial analysis including color flow and spectral analysis; Impression: Normal bilateral carotid duplex ultrasound exam.

Physicians Signature: _____



